

VINAYAKA MISSION'S RESEARCH FOUNDATION, SALEM

(Deemed to be University under section 3 of the UGC Act 1956)

Dentistry

Instructions / Note:

- 1. Answer all the questions. Each question carries one mark.
- 2. No negative marks for wrong answers.
- 3. Read each question carefully and answer in the OMR sheet provided for each question with only blue/ black pen to fill the circles in the OMR Sheet.
- 4. Return the question paper along with the OMR sheet.

Time: 90 Minute	S	
Venue:		[35X1=35]

Part-B

- 1. Ki67 protein level reaches its peak during
 - a. G1 phase
 - b. G2 phase
 - c. M phase
 - d. Both G2 and M phase
- 2. The histopathology does not show giant cells predominance
 - a. Brown tumor
 - b. Aneurysemal bone cyst
 - c.Giant cell granuloma
 - d.Non-ossifying fibroma
- 3. Histopathologically neurovascular bundles are seen in capsule of
 - a.Radicular cyst
 - b.Dentigerous cyst
 - c.Nasopalatine duct cyst
 - d.Lateral periodontal cyst
- 4. Myopthimystic anemia is a feature of
 - a.Osteoporosis
 - b.Osteopetrosis
 - c.Osteogenesis imperfecta
 - d. Vanishing bone disease

To the second

VINAYAKA MISSION'S RESEARCH FOUNDATION, SALEM

- 5. The snow capped pattern is a subtype of
 - a. Hypocalcification
 - b.Hypomaturation
 - c.Hypoplastic type
 - d.Hypoplastic-hypomaturation
- 6.Hamazaki wesenberg bodies in histopathology is a feature of
 - a. Wegener's granulomatosis
 - b.Midline lethal granuloma
 - c.Sarcidosis
 - d.Crohn's dieases
- 7. Survey and fact finding enquiries is a
 - a.Descriptive research
 - b.Fundamental research
 - c.Analytical research
 - d.Applied research
- 8. Cross sectional collection of data for an intensive analysis is an example for
 - a.Research method
 - b.Research technique
 - c.Library research
 - d.Laboratory research
- 9. Epithelial theque is histological feature of
 - a.Lateral periodontal cyst
 - b.Gingival cyst of new born
 - c.Thyroglossal duct cyst
 - d.Branchial cleft cyst
- 10.Leucocytoclastic vasculitis is a feature of
 - a.Midline lethal granuloma
 - b.Mycositis fungidosis
 - c. Wegener's granulomatosis
 - d.Lofgren's syndrome
- 11.Bcl2 gene mainly involved in the
 - a.Cell proliferation
 - c.Apoptosis
 - c.Angiogenesis
 - d.Receptor ligand interaction

To the state of th

VINAYAKA MISSION'S RESEARCH FOUNDATION, SALEM

- 12. Nevoid basal cell carcinoma syndrome is mapped to chromosome
 - a.9p22
 - b.9q22
 - c.19q22
 - d.19p22
- 13. Hydatid cyst is caused by larva of
 - a. Echinococcus granulosis
 - b.Echinococcus multilocular
 - c.Tenia solium
 - d.Tenia saginata
- 14.According to Praetorius 2006 classification of odontogenic ghost cell lesions the ghost cell odontogenic carcinoma is considered under
 - a.Group 1
 - b.Group 2
 - c.Group 3
 - d.Group 4
- 15. The cyst that contains low Sulphur containing amino acid is
 - a.Epidermoid cyst
 - b.Trichilemmal cyst
 - c.Bronchial cleft cyst
 - d.Lymphoepithelial cyst
- 16.A 12-year-old child has Class II malocclusion with deep bite and retruded mandible. What will be the treatment of choice?
 - a) Functional appliance
 - b) High pull head gear
 - c) Reverse head gear
 - d) Reverse twin block
- 17. The calcification of primary teeth begins about
 - a) 11th week of IUL
 - b) 12th week of IUL
 - c) 14th week of IUL
 - d) 16th week of IUL
- 18. Kinesiology is the study of movement resulting from action of
 - a) Nerve
 - b) Muscles
 - c) Blood vessels
 - d) Cells

To the same of the

VINAYAKA MISSION'S RESEARCH FOUNDATION, SALEM

- 19. During face mask therapy forces are applied
 - a) Parallel to the occlusal plane
 - b) 30 degree downward
 - c) 15 degree downward
 - d) 45 degree downward
- 20. Not true about couple
 - a) It will always lead to tipping and torque when applied edgewise
 - b) It will cause pure rotation at Centre of Resistance
 - c) It will not lead to change in centre of resistance
 - d) It will not always lead to tipping and torque when applied edgewise
- 21. Not true about lip bumper
 - a) Buccal displacements of deciduous molars
 - b) Distolingual rotation of molars
 - c) Distalization of molars
 - d) Lingual tipping of incisors
- 22. Stanley Kerber analysis is a modification of which analysis
 - a) Total arch perimeter
 - b) Tanaka Johnston
 - c) Moyer's analysis
 - d) Hixon and old father
- 23. A spring with 150gm load is activated to 3mm distance. The load deflection rate produced will be:
 - a) 150gm
 - b) 50gm
 - c) 300gm
 - d) 450gm
- 24. An intensely negative emotional response to a minimal or non-existent defect in the patient's appearance is
 - a) Panic disorder
 - b) Bipolar disorder
 - c) Attention deficit disorder
 - d) Body dysmorphic disorder
- 25. Surface roughness of an orthodontic miniscrew implant can be measured by:
 - a) Gyrometer
 - b) Androidometer
 - c) Profilometer
 - d) Resonance analyzer

To the second

VINAYAKA MISSION'S RESEARCH FOUNDATION, SALEM

26. Eruption cyst is most commonly seen in	26.Eru	ption	cyst is	most	commonl	ly seen	in
--	--------	-------	---------	------	---------	---------	----

- a) Primary second molar
- b) Primary canine
- c) Primary first molar
- d) Primary incisors
- 27.Ulceration of the sublingual area in infants was first described by:
 - a) Riga
 - b) Fede
 - c) Cohen
 - d) Cardarelli
- 28. Father of modern day psychology is:
 - a) Jean Piaget
 - b) Sigmund Freud
 - c) Eric Erikson
 - d) Maslow
- 29. The term audio-analgesia is also known as:
 - a) Hypnosis
 - b) Voice control
 - c) HOME
 - d) White noise
- 30. Which of the following classification of uvula patients will have an increased risk of developing airway obstruction especially during conscious sedation:
 - a) +4
 - b) +1
 - c) +2
 - d) +3
- 31.All are mixed nerves except
 - a) Accessory
 - b) Glossopharyngeal
 - c) Facial
 - d) Trigeminal
- 32. Rigid but not load bearing
 - a) 2.7mm reconstruction plate
 - b) 2.4mm reconstruction plate
 - c) DCP or lag screw
 - d) 2mm mini plate

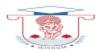

VINAYAKA MISSION'S RESEARCH FOUNDATION, SALEM

- 33.All are true for maxillary fracture except
 - a) Geriatric maxillary fracture difficult to treat
 - b) Paediatric maxillary fracture is more comminuted
 - c) Midpalatal fracture is 8% incidence
 - d) All 4 Buttresses are seldom fracture
- 34. Severe cervical spine fracture, how will you maintain the stability
 - a) Right cervical collar
 - b) Soft cervical collar
 - c) Backboard
 - d) Holding with hand
- 35.A patient with Ludwigs angina came to the emergency with signs of difficulty in breathing. The emergency treatment in such patients would involve
 - a) Tracheostomy
 - b) Oropharyngeal intubation using fibre optic guidance
 - c) Cricothyrotomy
 - d) Incision and Drainage

